# Infantile Subdural Hemorrhage and Cortical Vein Thrombosis

#### INTRODUCTION

Infants who are found to have acute subdural hematomas without evidence of trauma are often assumed to be victims of abusive head trauma.

When infants who have acute subdural hematomas are found to have acute limb and rib fractures as well as signs of external and internal trauma, the diagnosis of abuse is usually straightforward.

When these other signs of abuse are absent pediatricians are still likely to conclude that the most likely cause of the acute subdural hematoma is abusive head trauma.

#### OBJECTIVES

A consensus statement on abusive head trauma in infants written by radiologists and pediatricians and published in 2018 stated the following:

There is no reliable medical evidence that cerebral sinovenous thrombosis is causative in the constellation of injuries of AHT:

The term constellation is purposefully vague, and can refer to bruises, broken bones, neck injury, internal organ injury, and the like

We wondered about the role of venous thrombosis when a constellation of injuries was not present.

In other words, in infants who have acute subdural hematoma and no other evidence of trauma, is it possible that the presence of cortical venous thrombosis causes or contributes to the hematoma?

injury on an infant. hospital.

We reviewed cases referred to our office which had the following features:

trauma

All had undergone head CT/MR and EEG testing All had cervical MR scans All had undergone neurologic consultations

No alternative diagnoses were considered

Joseph Scheller, MD

Private Practice Neurology. Baltimore Maryland USA

#### MATERIALS AND METHODS

**Our office serves as a national center for attorneys** or families seeking a second opinion when a parent or caregiver has been accused of inflicting a head

In many of these cases the assumption of child abuse is stated while the child is still in the emergency room. Typically, an abuse specialist is consulted within hours of the child arriving to the

When the head CT reveals an acute subdural hematoma, a child neurologist is typically consulted. In most cases referred to us the child neurologist accepts the diagnosis of the pediatrician and focuses on the treatment of the neurologic complications.

No external injury No internal organ injury No neck injury No limb or rib fractures No skull fx/scalp swelling Acute subdural hemorrhage **Cortical vein thrombosis** All had been diagnosed as victims of abusive head

None underwent thrombophilia testing

Ten infants met	the study criteria
Findings	Mean Age 3
	5 males 5 fe
	10/10 had re
	<b>-5/10 intrar</b>
	-4/10 multila
	-2/10 unilate
	6/10 were m
	5/10 vomitir
	7/10 came to
	0/10 had thr
Imaging	3/10 had sul
	2/10 also ha
	1/10 intrapa
	1/10 restrict
Outcome	All children
	developed 6

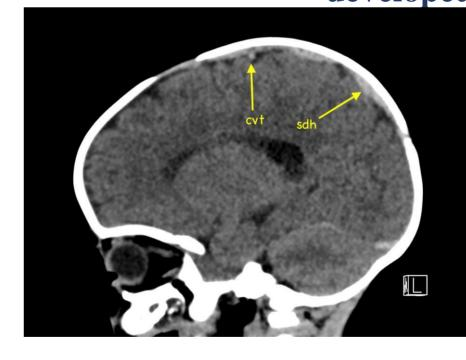

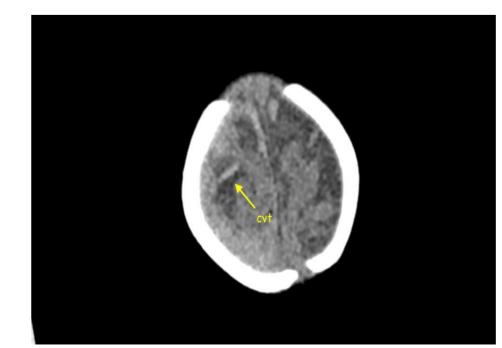

#### FINDINGS



- **3** months (**1-6** months)
- emales
- etinal hemorrhages
- retinal
- layer
- teral
- nacrocephalic
- ing the 1<sup>st</sup> symptom
- to the ER for seizures
- rombophilia testing
- bdural hygromas
- ad SAH
- arenchymal heme ted diffusion
- n were normally developed 6 months later

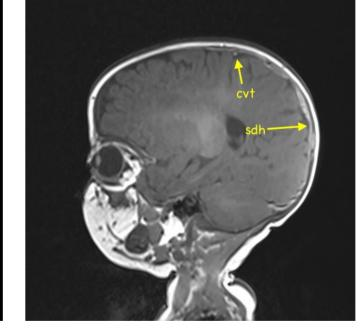

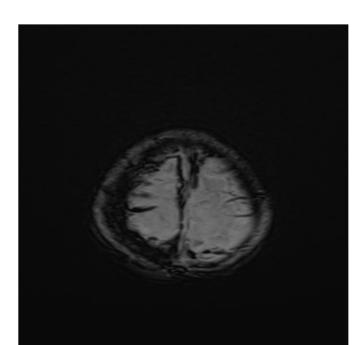

- 1. Infants who are found to have an acute subdural hematoma but no other evidence of trauma are assumed to be abuse victims, even by neurologists. This is likely due to the associated presence of retinal heme.
- 2. Some infants with acute subdural hematoma without evidence of trauma are found to have cortical venous thrombosis.
- 3. These children come to the hospital for seizures, and they tend to be macrocephalic.
- 4. These children tend to have normal developmental follow up
- 5. Pediatricians who diagnose cortical venous thrombosis in infants who have acute subdural hemorrhages assume that the latter finding is responsible for the former. Neurologists should consider the idea that acute subdural hemorrhages in infants can be be caused by cortical venous thrombosis.

### REFERENCES

Vaslow DF. Chronic subdural hemorrhage predisposes to development of cerebral venous thrombosis and associated retinal hemorrhages and subdural rebleeds in infants. Neuroradiol J. 2022 Feb;35(1):53-66. doi: 10.1177/19714009211026904. Epub 2021 Jun 25. PMID: 34167377; PMCID: PMC8826291

Anderst J, Carpenter S, Frazier T, Appavu B, Noetzel M, Beslow LA, Sharma M; International Pediatric Stroke Study Investigators. Subdural hemorrhage in a cohort with cerebral sinovenous thrombosis: Application to abusive head trauma. Child Abuse Negl. 2021 Jul;117:105119. doi: 10.1016/j.chiabu.2021.105119. Epub 2021 May 20. PMID: 34023741.

Zahl SM, Mack JA, Rossant C, Squier W, Wester K. Thrombosis is not a marker of bridging vein rupture in infants with alleged abusive head trauma. Acta Paediatr. 2021 Oct;110(10):2686-2694. doi: 10.1111/apa.15908. Epub 2021 May 20. PMID: 33964045; PMCID: PMC8519117.

Felling RJ, Hassanein SMA, Armstrong J, Aversa L, Billinghurst L, Goldenberg NA, Lee JE, Maxwell EC, Noetzel MJ, LoW. Treatment and outcome of childhood cerebral sinovenous thrombosis. Neurol Clin Pract. 2020 Jun;10(3):232-244. doi: 10.1212/CPJ.000000000000000720. PMID: 32642325; PMCID: PMC7292564.

## CONTACT

Email: mysonthedoctor@gmail.com









