



Effect of Thalidomide in immune mediated paradoxical reaction in childhood CNS tuberculosis

ICNC 2024 Footprints to the future
INTERNATIONAL CHILD
NEUROLOGY CONGRESS
Cape Town, South Africa I May 6-10, 2024

Pawan K Ghanghoriya¹, Prashant Jauhari¹, Mohan S Sundaram¹, Atin Kumar², Sheffali Gulati¹

¹Child Neurology Division, Department of Pediatrics, AIIMS, New Delhi, ²Department of Radiology, AIIMS, New Delhi, India

(Correspondence: pjauhari0@gmail.com)

Introduction

Immune mediated paradoxical reaction (PR) in HIV negative CNS tuberculosis (TB) is frequently encountered.

In CNS TB, tumour necrosis factor- alpha (TNF- α) plays a important role in containing the infection, granuloma formation, CSF pleocytosis and increased blood brain barrier permeability.

High TNF-α levels may lead to exaggerated immune reaction and tissue destruction leading to TB associated paradoxical worsening.

The current retrospective analysis focussed on the indications and response of add-on thalidomide (TNF- α blocker) in childhood CNS tuberculosis with immune mediated paradoxical reaction.

Methodology

Retrospective data analysis

Hospital case records of children with CNS TB being followed up in our hospital were screened for documentation of clinico-radiological immune mediated PR.

PR was defined as worsening of pre-existing tuberculous lesions or appearance of new lesions in patients whose clinical symptoms have worsened after an initial improvement with anti-tubercular therapy (ATT).

Children with PR who did not respond to standard ATT, five day pulse methylprednisolone and dexamethasone (4-6 weeks) were initiated on Thalidomide (THD) and were included for analysis.

Clinical and radiological response was recorded after three months of thalidomide therapy

Patients with drug resistant tuberculosis or with HIV coinfection were excluded.

Demographic, clinical, laboratory and neuroimaging data were entered on an excel sheet and analysed

Observation

Forty-Seven children with TBM were registered during the study period (January 2022 to October 2023).

Seven (14.89%) patients received THD along with 4-drug ATT and steroids. (Table 1)

Clinically 3/7 had hydrocephalus (HCP) [Increased tuberculomas +-midline shift (3/4)], despite a functioning ventriculoperitoneal shunt; optico-chiasmatic arachnoiditis (OCA) (4/7)) and 3/7 had significantly increased basal exudates with steroid toxicity.

Mean dose and duration of THD was 4.88mg/kg(3-8 mg/kg) and 3.7months(1-6 months) respectively

Radiological response was observed in 83.6%(5/6) and two-point improvement in PCPC scale at 3 months was seen in 50% (3/6) Adverse events- SNHL occurred in one child (causality ?multifactorial) and THD was stopped. Transaminitis occurred in two (one had hepatitis A), leukopenia in one (resolved spontaneously).

Age/ gender	Diagnosis	THD dose	THD duration	Clinico- radiological	Adverse event	PCPC scale
g				response		
4 y/M	TBM/HCP	3mg/kg	3 months	No response	none	No change
14y/F	TBM/OC A	4mg/kg	5 months	Yes	Transaminitis	No change
10y/F	Disseminat ed TB/ PR	4.2mg/kg	3 months	Yes	leukopenia	Improved 3 to 1
13/F	Disseminat ed TB	8mg/kg	4 months	Yes	Transaminitis	Improved from 3 to 1
7y 6 month/F	Disseminat ed TB	3 mg/kg	4months	Yes	none	No change
11yr5 months/M	TBM/HCP /OCA	6mg/kg	6 months	Yes	none	Improved from 4-2
8yr7month/ M	TBM/HCP /OCA	6mg/kg	1month	_	SNHL	_

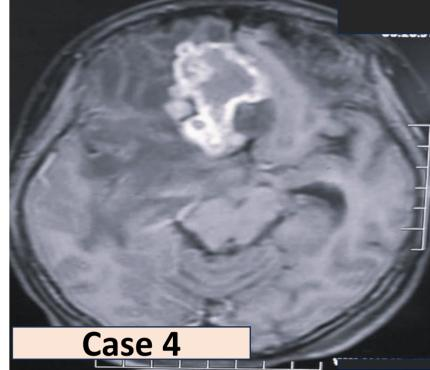

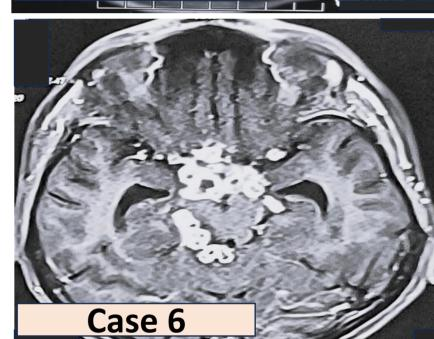

Pre Thalidomide

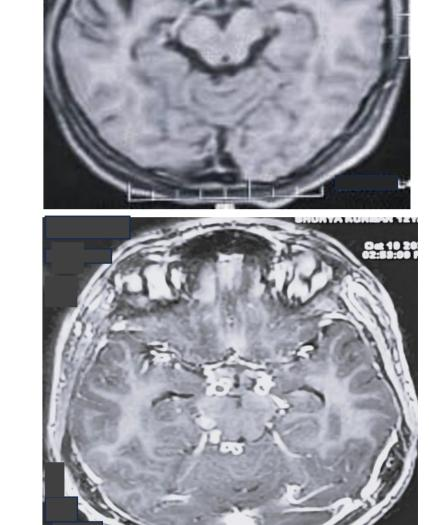

Conclusion

A three to six month course of thalidomide at a dose of 4-8mg/kg showed significant radiologic improvement in 84% and clinical improvement in 50% in steroid refractory immune mediated paradoxical reaction in children with CNS TB.

References

- Davis AG, Donovan J, Bremer M, Van Toorn R, Schoeman J, Dadabhoy A, Lai RPJ, Cresswell FV, Boulware DR, Wilkinson RJ, Thuong NTT, Thwaites GE, Bahr NC; Tuberculous Meningitis International Research Consortium. Host Directed Therapies for Tuberculous Meningitis. Wellcome Open Res. 2021 Jul 1;5:292.
- 2. Schoeman JF, Springer P, Ravenscroft A, Donald PR, Bekker LG, van Rensburg AJ, Hanekom WA, Haslett PA, Kaplan G. Adjunctive thalidomide therapy of childhood tuberculous meningitis: possible anti-inflammatory role. J Child Neurol. 2000 Aug;15(8):497-503.
- van Toorn R, Solomons RS, Seddon JA, Schoeman JF. Thalidomide Use for Complicated Central Nervous System Tuberculosis in Children: Insights From an Observational Cohort. Clin Infect Dis. 2021 Mar 1;72(5):e136-e145.
- van Toorn R, du Plessis AM, Schaaf HS, Buys H, Hewlett RH, Schoeman JF. Clinicoradiologic response of neurologic tuberculous mass lesions in children treated with thalidomide. Pediatr Infect Dis J. 2015 Feb;34(2):214-8.